

# Caso clínico 8

Control Radiográfico implantes  
extra-cortos / X-ray control of  
extra-short implants

**Colaboración:**

Dr. Juan Pedro Mazón

Cliniksalud Odontólogos - Valencia

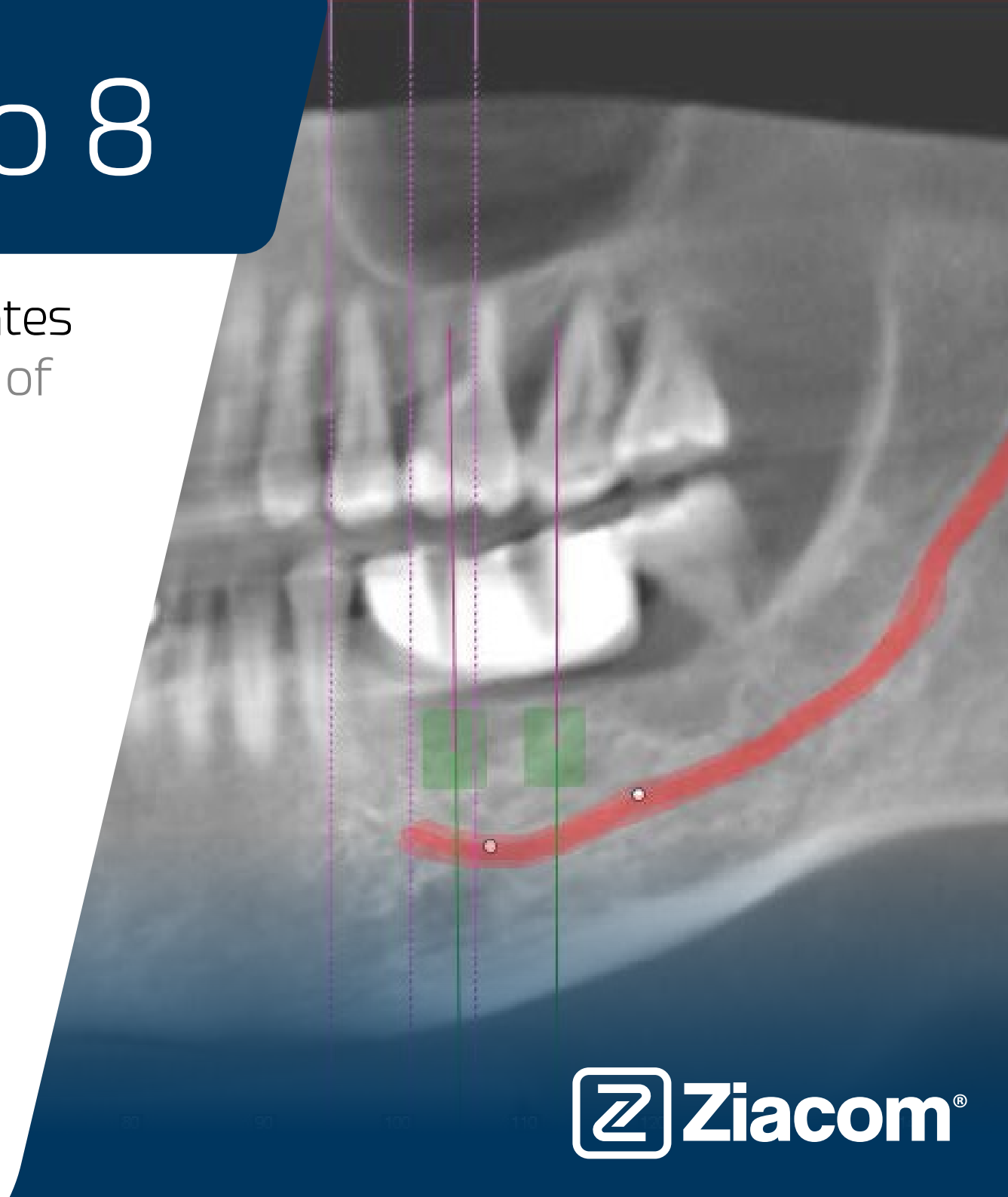

- Género: Femenino
- Edad: 59 años
- Tratamiento: Colocación de Implantes extra cortos
- Tipo y talla de implante: OST®
- 36 y 37 ø 5,25\*6,5mm

- Gender: Female
- Age: 59 years old
- Treatment: extra-short implants
- Type and Implan size: OST®
- 36 y 37 ø 5,25\*6,5mm



OST®





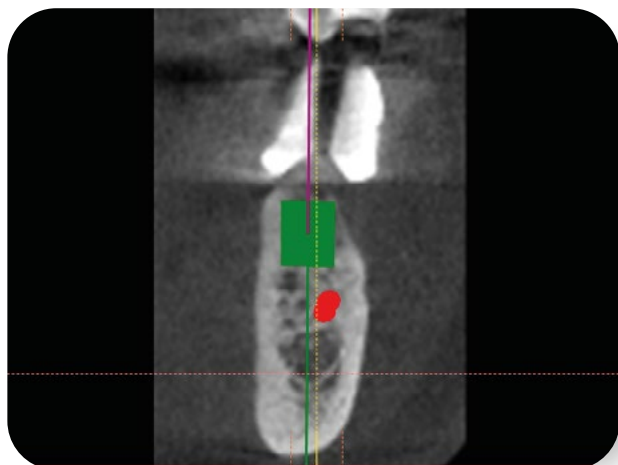

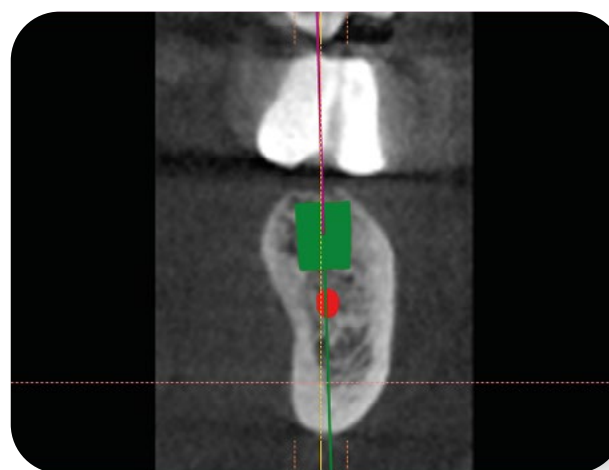

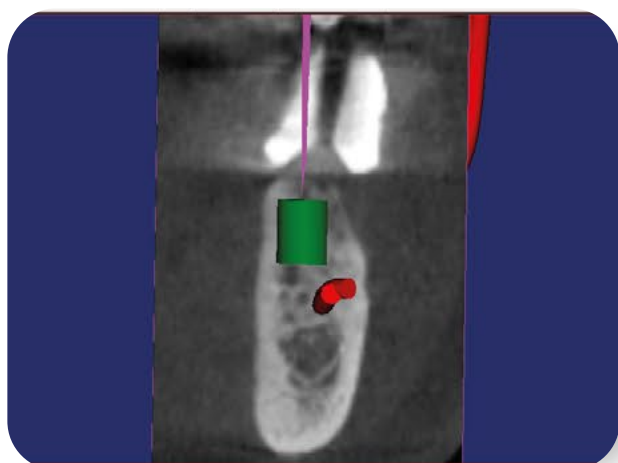

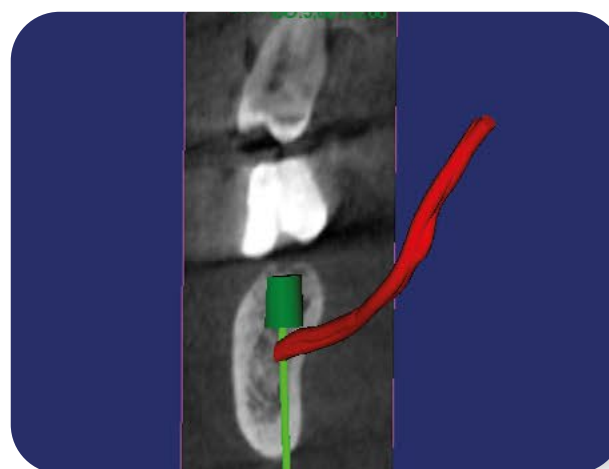

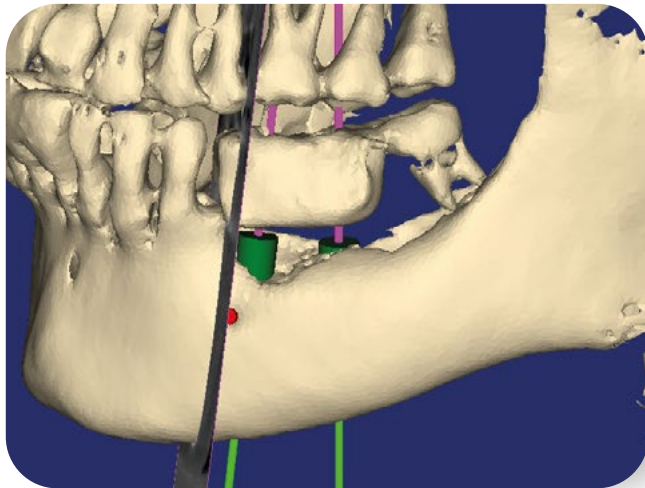

RECONSTRUCCIÓN 3D /  
3D RECONSTRUCTION



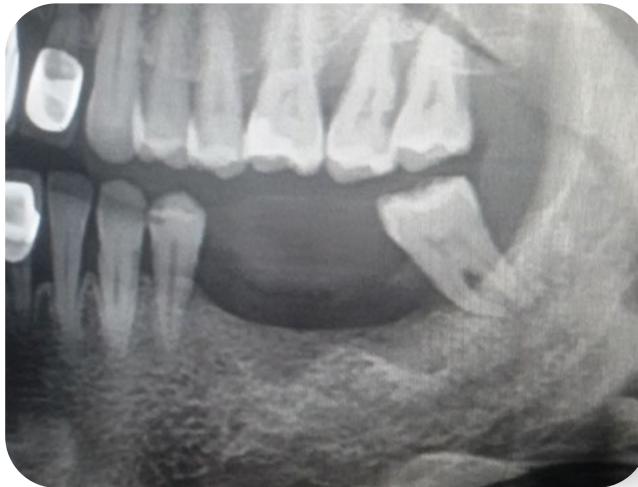

RX INICIAL 27/11/2014 /  
INITIAL X-RAY 27/11/2014



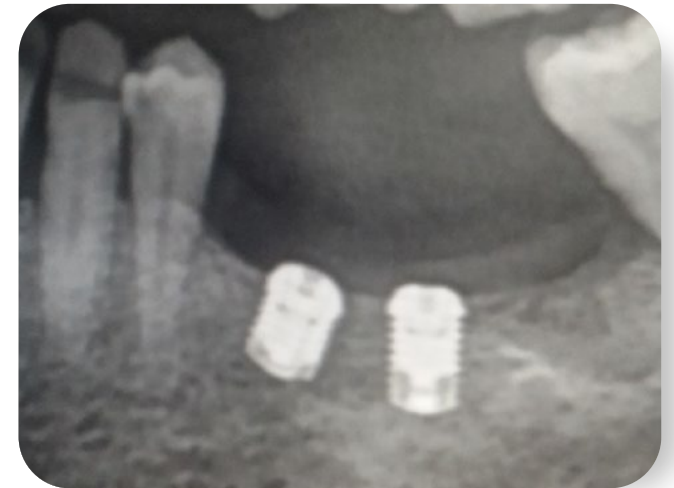

RX POSTQUIRÚRGICA 15/01/2015 /  
POST SURGICAL X-RAY 15/01/2015



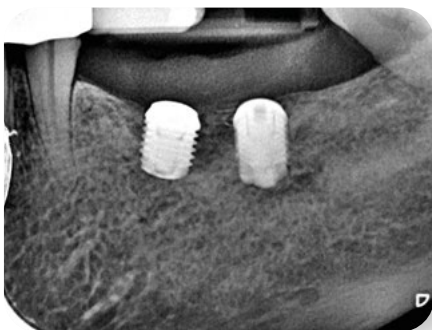

RX CONTROL A LOS 7 DIAS  
(22/01/2015) /  
X-RAY CONTROL  
7 DAYS (22/01/2015)



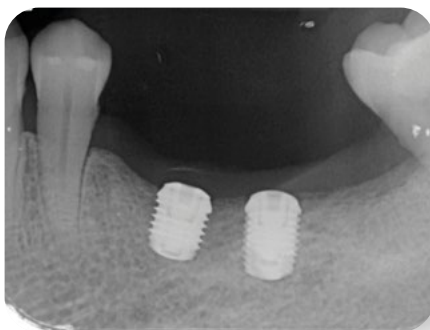

RX CONTROL A LOS  
2 MESES (12/03/2015) /  
X-RAY CONTROL 2  
MONTHS (12/03/2015)



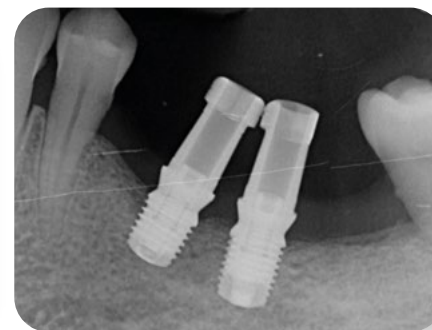

RX CON TRANSFER DE  
IMPRESIÓN  
(3 MESES) (9/04/2015) /  
X-RAY WITH  
IMPRESSION TRANSFER  
(3 MONTHS) (9/04/2015)



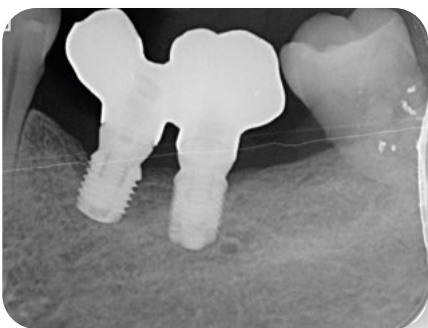

RX CONTROL PRÓTESIS  
(4 MESES) 7/05/2015 /  
PROSTHESIS CONTROL  
X-RAY (4 MONTH) 07/05/2015



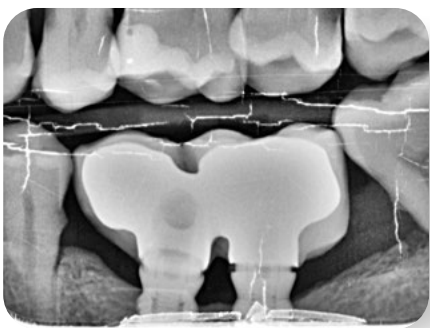

RX CONTROL  
(2 AÑOS) 16/03/2017 /  
X-RAY CONTROL  
(2 YEARS) 16/03/2017





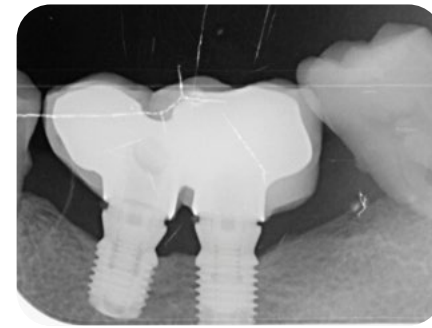

**Ziacom<sup>®</sup>**

Together for **health**